



EscharEx[®] for VLU

Case Studies

May 3, 2025



Cyaandi R. Dove, DPM¹

MW2013 & MW2017 (ChronEx) Studies Design



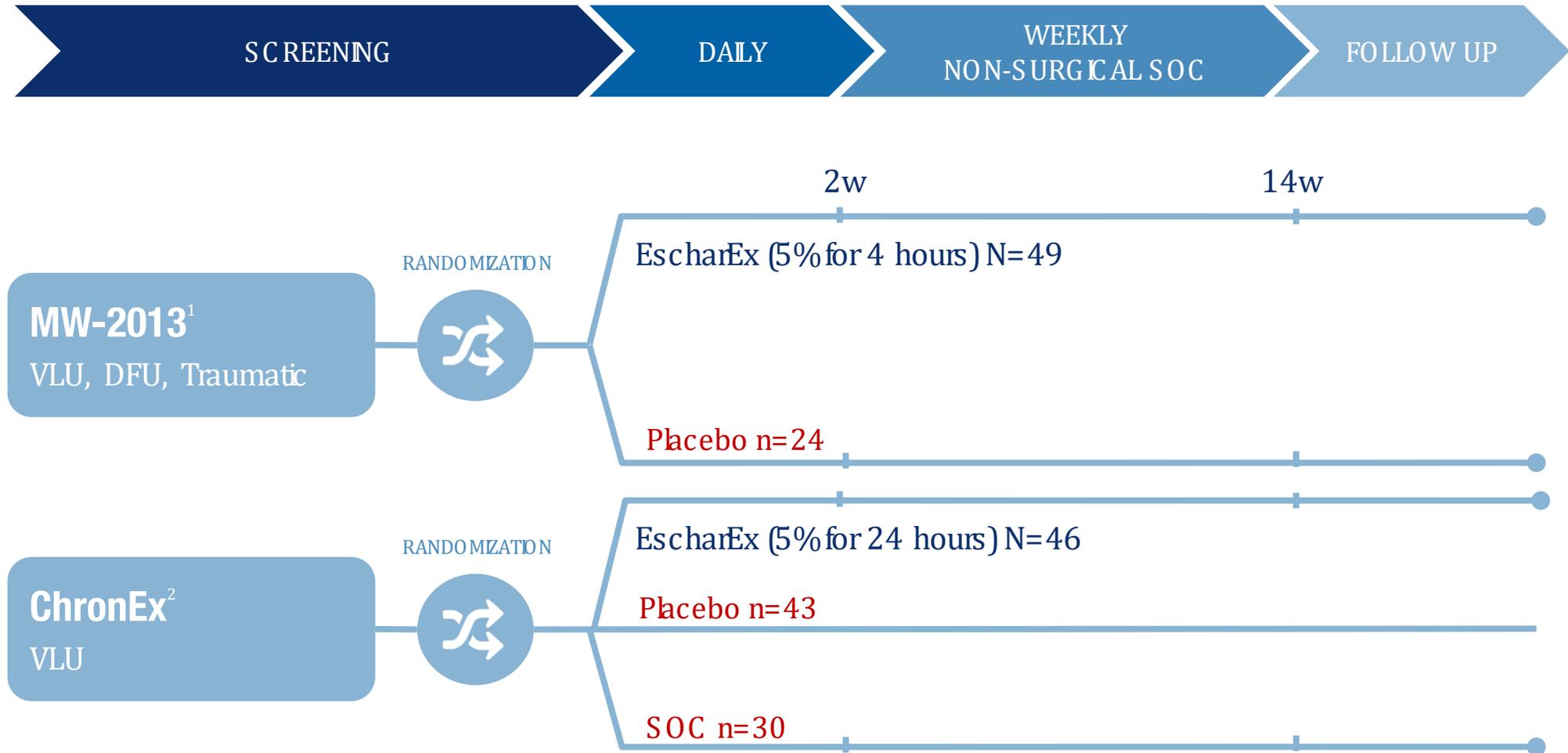

Case Study 1

Patient: 80-years-old Female

Clinical presentation: 68cm² VLU on left lower leg

Therapeutic outcome: ≥90% debridement and ≥75% granulation by day 7, STSG on week 1 and wound healing in 8 weeks.

Screening



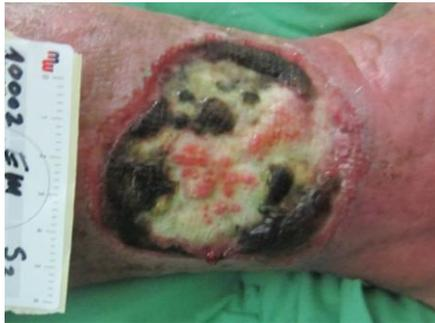

Post 1st Tx



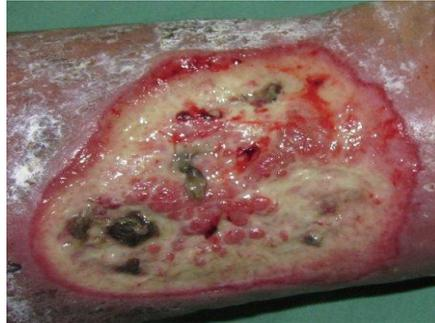

Post 7th Tx



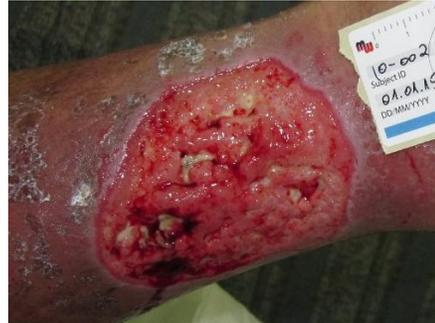

Weekly - wk 1



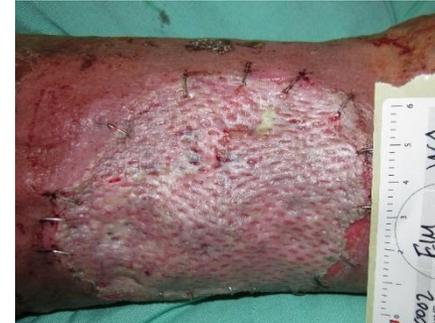

Post STSG – 3mo



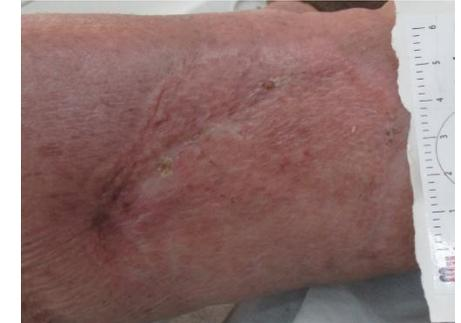

Treatment timeline

Case Study 2

Patient: 30-years-old Male

Clinical presentation: 80.75cm² VLU on left leg

Therapeutic outcome: ≥90% debridement and ≥75% granulation by day 3, STSG on week 1 and wound healing in 2 weeks.

Screening



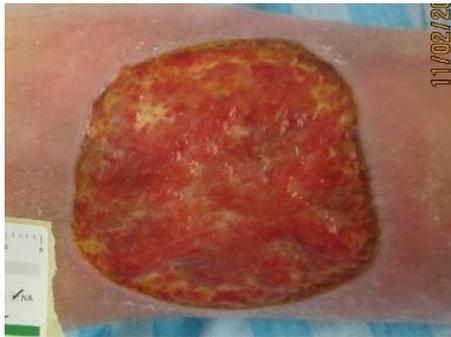

Post 3rd Tx



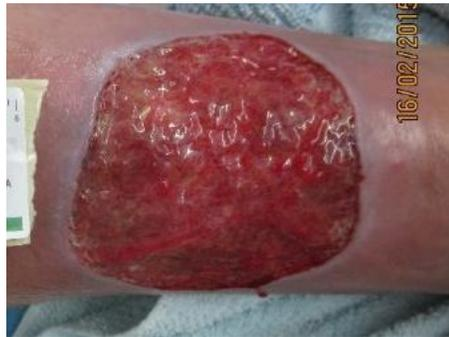

Weekly - wk 1



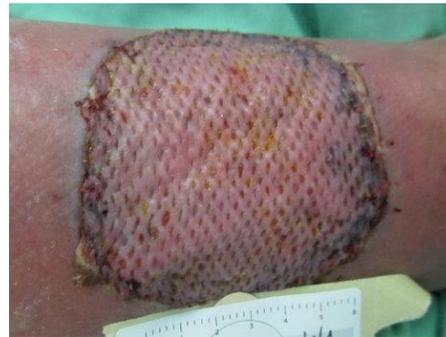

Weekly – wk 4



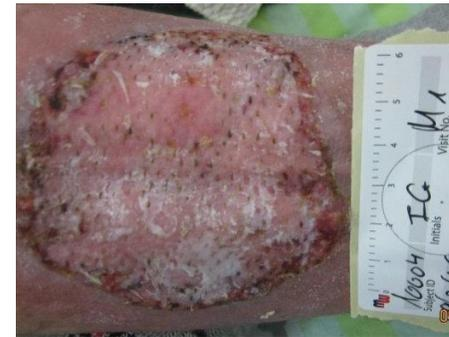

Weekly – wk8



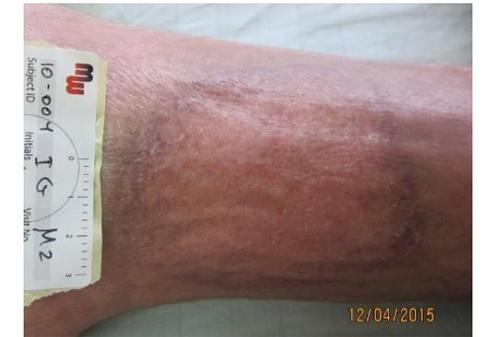

Treatment timeline

Case Study 3

Patient: 77-years-old Male

Clinical presentation: 5.4cm² VLU on Right lower leg

Therapeutic outcome: Complete debridement and complete granulation by day 3, STSG during week 1 and wound healing in 4 weeks.

Screening



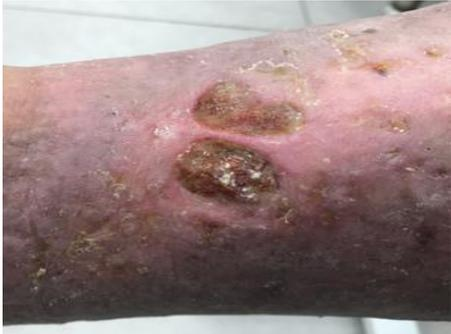

Post 1st Tx



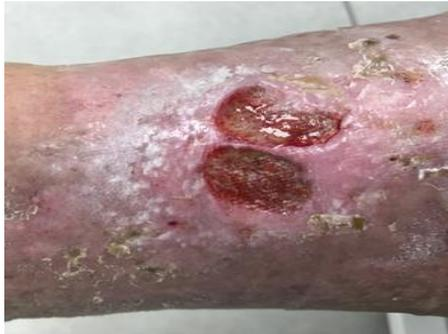

Post 3rd Tx



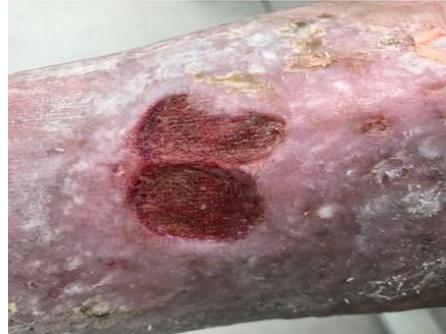

Weekly - wk 4



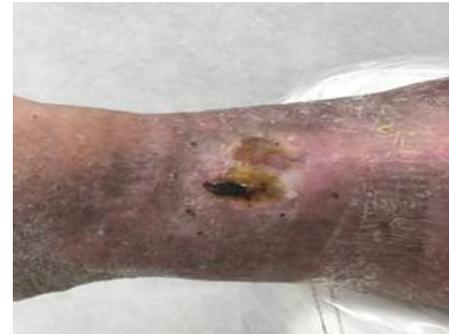

Weekly - wk 5



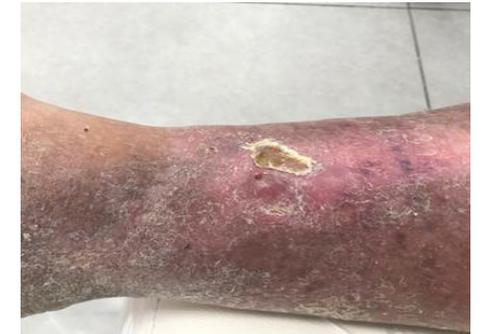

Treatment timeline

Case Study 4

Patient: 68-years-old Female

Clinical presentation: 10.1cm² VLU on right lower leg

Therapeutic outcome: Complete debridement and complete granulation by day 3 and wound healing in 5 weeks.

Screening



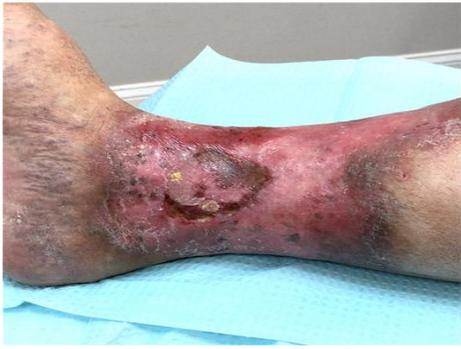

Post 1st Tx



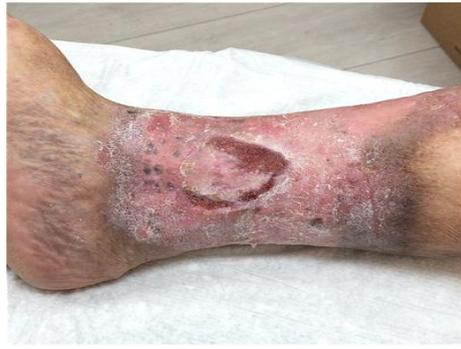

Post 3rd Tx



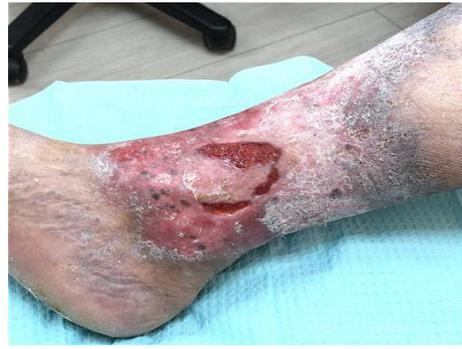

Weekly - wk 2



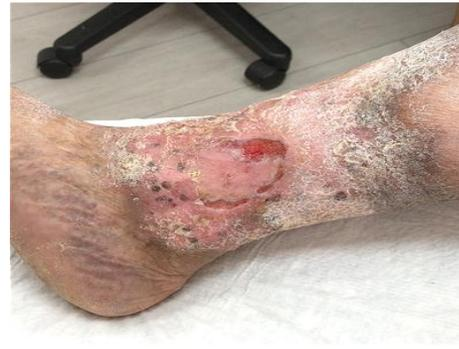

Weekly - wk 5



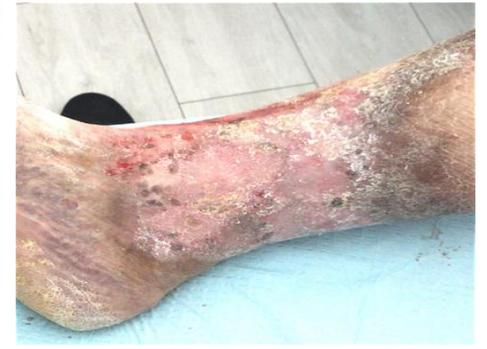

Treatment timeline

Thank you!